## Dental History

- Most recent dental exam:  
1-Aug-1994
- Most recent dental treatment:  
16-Feb-1994
- Most recent dental X-Ray:  
31-Jan-1994
- Teeth are cleaned:  
6 mo.
- Significant event:  
Check-up



Retracted MIP

Fig. 14

NEW SHEET

## Diagnostic Opinion: PERIODONTAL

---



244

Full-Mouth Radiographs

Fig. 15

NEW SHEET

# Diagnostic Opinion: PERIODONTAL



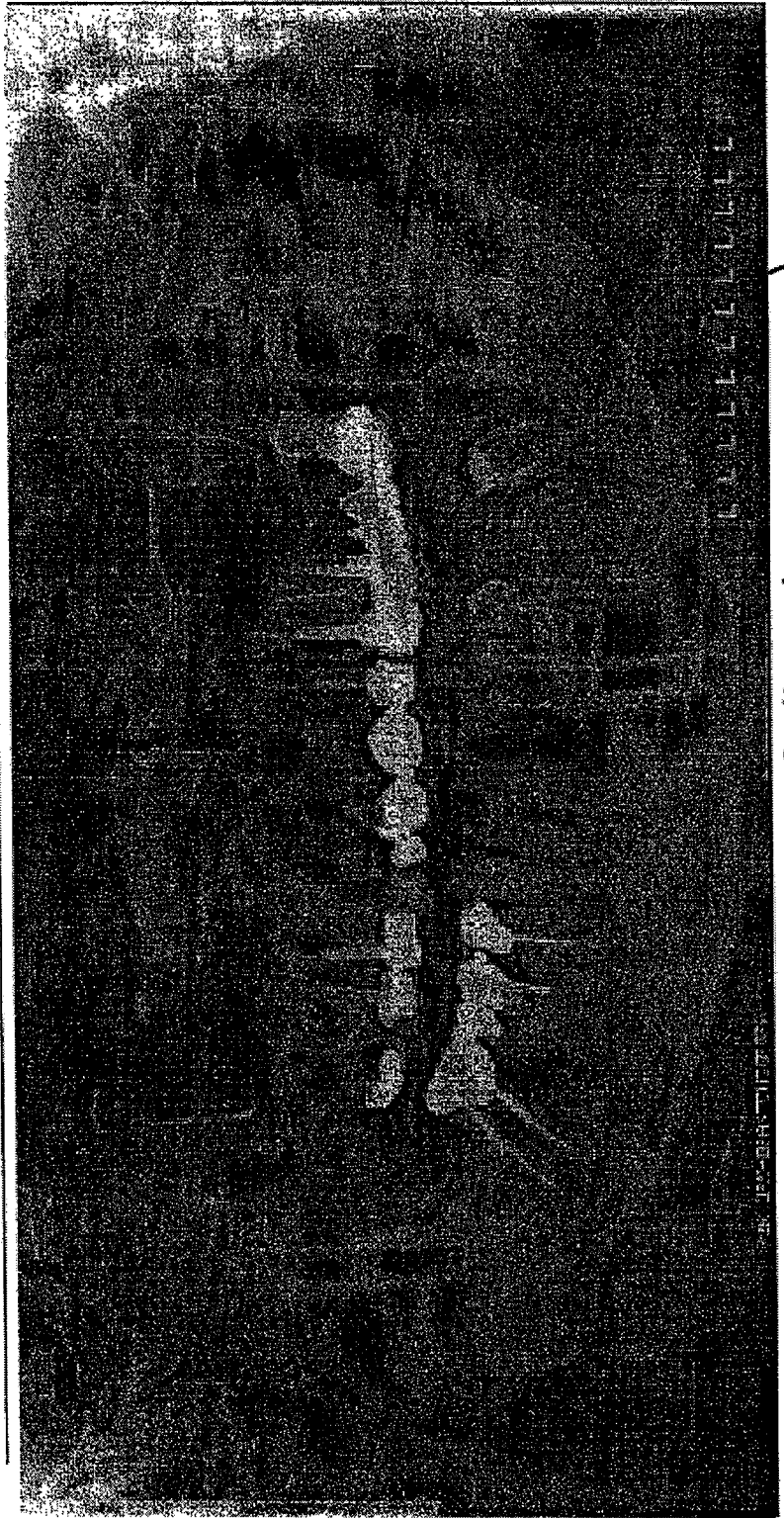

Panoramic Radiograph

246

Fig. 16

# Diagnostic Opinion: PERIODONTAL

☐ Gingivitis (AAP1) ☒ Mild (AAPII) ☐ Moderate (AAPIII) ☐ Severe (AAPIV)

Modified by:

Attachment Loss / Chronic Periodontitis (bone loss):

☐ Site Specific Bone Loss:

☒ Horizontal Bone Loss: 2-15, 18-31

☐ Aggressive Periodontitis:

☐ Secondary Occlusal Traumatism:

☐ Apical Root Resorption:

☐ Abrasion:

☐ Recession:

252

Fig. 17

# Diagnostic Opinion: PERIODONTAL

RISK ASSESSMENT: ☒ Low ☐ Moderate ☐ High

C<sub>254</sub>

Generalized Prognosis: ☒ Good ☐ Fair ☐ Poor ☐ Hopeless

Specific Prognosis:

☒ Good: 2-15, 18-31

☐ Fair:

☐ Poor:

☐ Hopeless:

Fig. 18

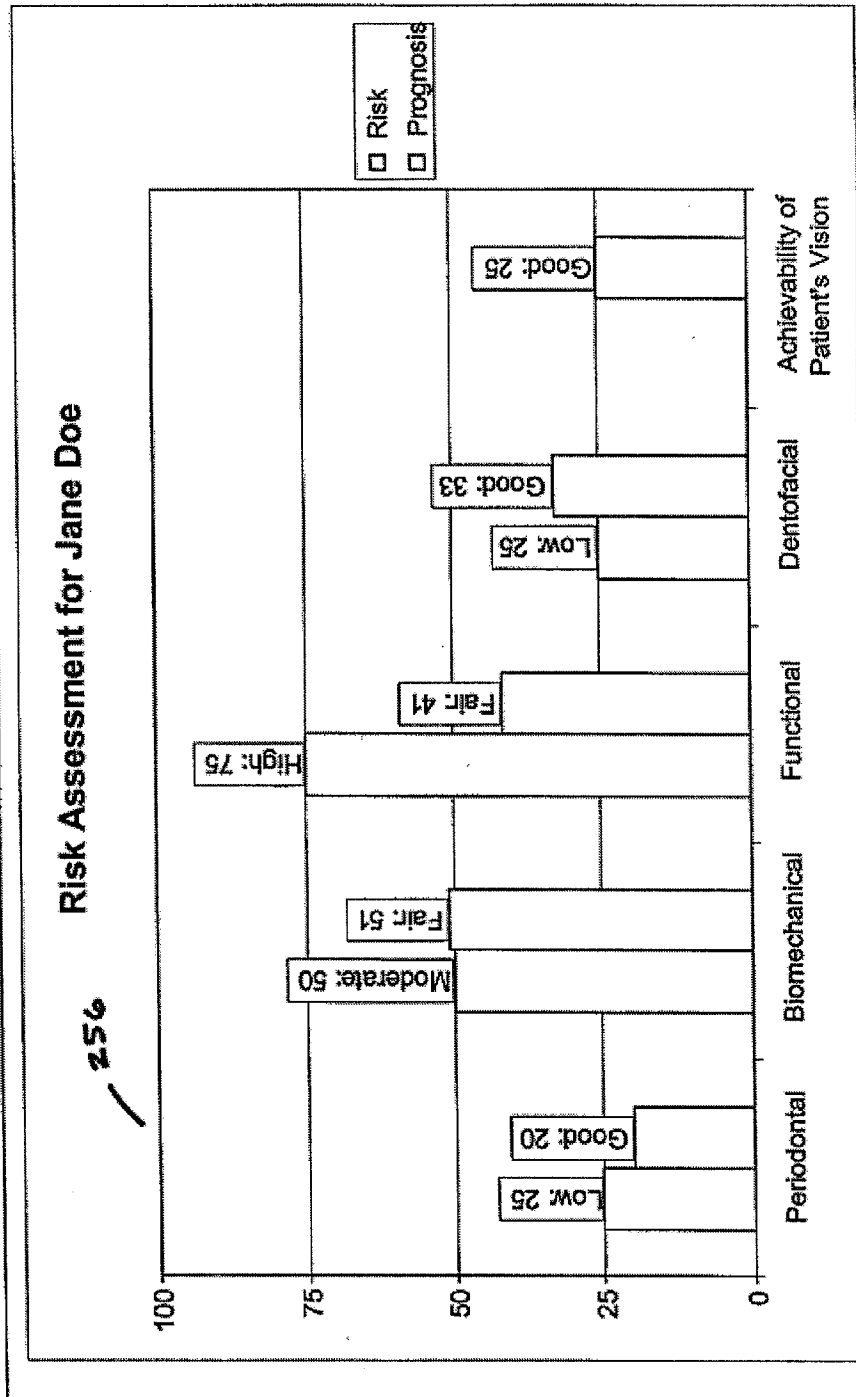

Fig. 19